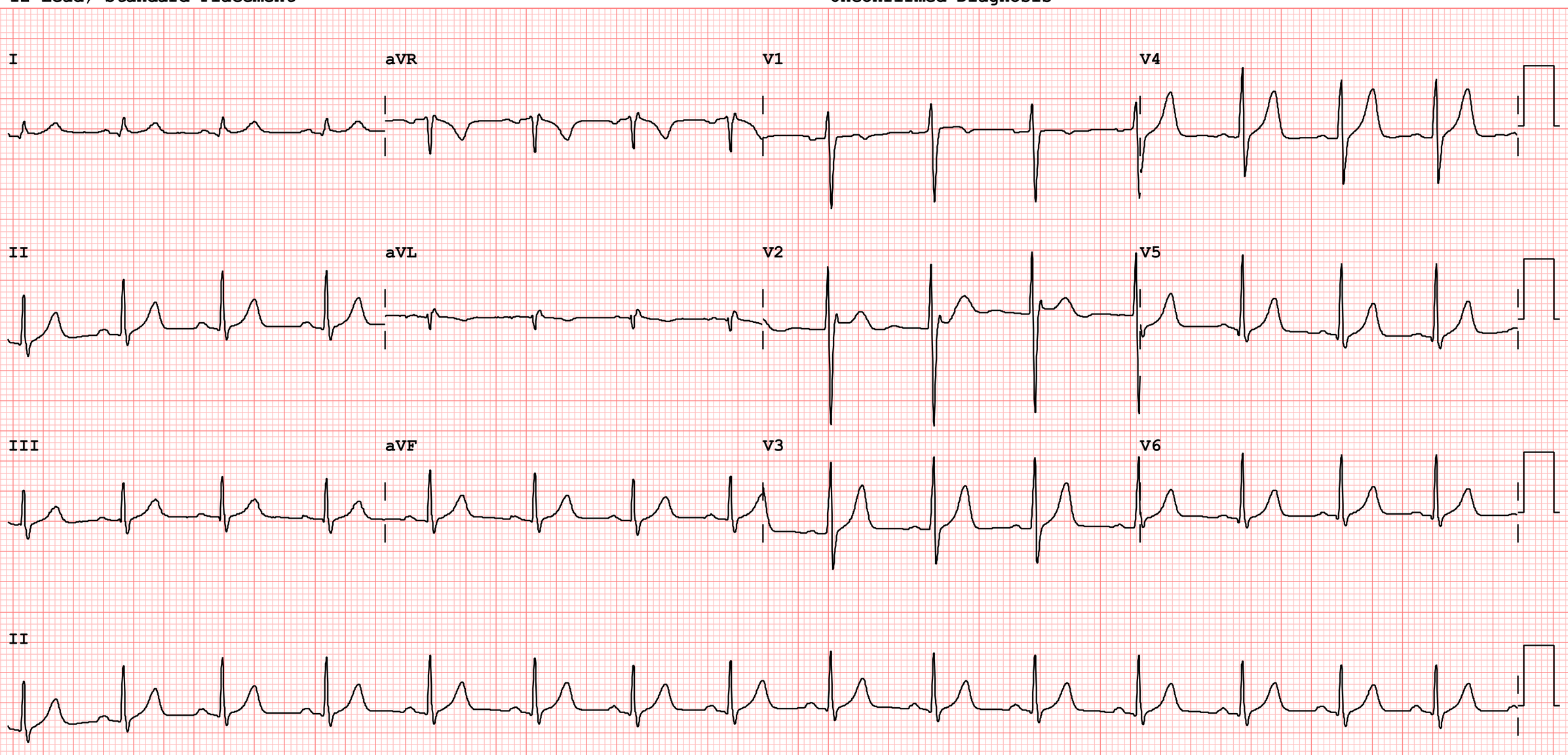
ANAMALA GOUTHAM 09/09/2024 12:01:11

15 Years Male SRINIVASA HEART CENTRE,HNK,WGL.

Rate	90	. ---------- PEDIATRIC ECG INTERPRETATION ----------
RR	667	. SINUS RHYTHM.....normal P axis, V-rate 60-119
PR	138	. BASELINE WANDER IN LEAD(S) V3,V4,V5,V6
QRSD	95	
QT	338	
QTcB	414	
QTcF	387	
--AXIS--		
P	53	
QRS	64	
T	69	

- NORMAL ECG -

12 Lead; Standard Placement Unconfirmed Diagnosis



Device: Speed: 25 mm/sec Limb: 10 mm/mV Chest: 10.0 mm/mV F 60~ 0.15-150 Hz 100B CL P?